

Shape-Based Alignment of Hippocampal Subfields: Evaluation in Postmortem MRI

Paul A. Yushkevich¹, Brian B. Avants¹, John Pluta^{1,2}, David Minkoff^{1,2},
John A. Detre^{1,2}, Murray Grossman², and James C. Gee¹

¹ Department of Radiology, University of Pennsylvania

² Department of Neurology, University of Pennsylvania

Abstract. This paper estimates the accuracy of hippocampal subfield alignment via shape-based normalization. Evaluation takes place in post-mortem MRI dataset acquired at 9.4 Tesla with many averages and approximately 0.01 mm³ voxel resolution. Continuous medial representations (cm-reps) are used to establish geometrical correspondences between hippocampal formations in different images; the extent to which these correspondences match up subfields is evaluated and compared to normalization driven by image forces. Shape-based normalization is shown to perform only slightly worse than image-based normalization; this is encouraging because the former is more applicable to *in vivo* MRI, which typically lacks features that distinguish hippocampal subfields.

1 Introduction

The hippocampus is arguably one of the most fascinating structures in the brain, and much remains unknown about its precise role in the memory system [13]. Neurons in the hippocampus are uniquely susceptible to neurodegenerative disorders, and, in particular, Alzheimer’s disease (AD) [5]; imaging-based hippocampal volumetry is a reliable early predictor of AD onset [9, 15]. The hippocampus is not a uniform structure: it is formed by two interlocking folded layers of neurons, the *cornu Ammonis (CA)* and the *dentate gyrus (DG)*, which are further divided into subfields and subserve different functional roles. Non-uniform neuron loss across the hippocampal subfields has been reported in neurodegenerative disorders [3, 4, 18], as has a non-uniform rate of neuroplasticity [8, 10, 14].

Recently, there has been much interest in measuring subfield-level changes associated with neurodegenerative diseases using MRI. However, it is very difficult to identify the boundaries of hippocampal layers in clinical MRI modalities, since the dark band separating these layers, formed by the vestigial hippocampal sulcus (VHS) and strata radiata (SR), is thinner than the typical voxel resolution. In the absence of MRI acquisitions that specifically target the hippocampus (e.g., [22]), the labeling of subfields relies primarily on shape cues, i.e., on the position of the subfields relative to the overall hippocampus shape. The primary instance of this approach is the Washington University hippocampus atlas [6, 16], in which the hippocampus template was manually labeled with the help of an anatomical reference [7].

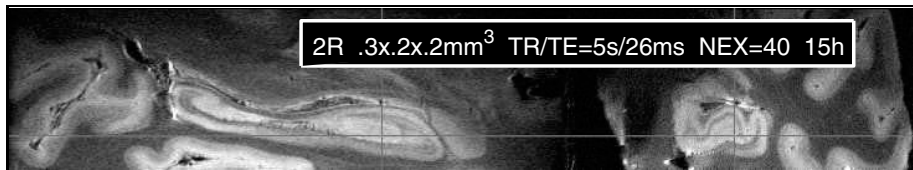

Fig. 1. Sagittal and coronal views of one of the postmortem hippocampus MRIs

Our group is developing an atlas of the human hippocampus using high-field postmortem MRI [19]. Imaging at 0.01 mm^3 voxel resolution, we are able to separate hippocampal layers and label the major subfields of the hippocampus. However, one of the main challenges associated with this atlas is how to effectively apply it to *in vivo* studies in which there are few reliable intensity features within the hippocampus. A natural approach is to use shape cues to map subfields from the atlas to manually or automatically generated segmentations of the hippocampus from *in vivo* data; as is typically done for the Washington University atlas [12, 16]. The goal of this paper is to evaluate how accurately shape-based normalization aligns hippocampal subfields between subjects.

A full evaluation of this kind would require a dataset where *in vivo* and *post-mortem* images for the same subjects would be available. In absence of such data, we restrict our attention to the postmortem dataset, making a somewhat strong assumption that the segmentation of the overall hippocampus in the post-mortem dataset would be sufficiently similar to the segmentation in *in vivo* data. Clearly, both manual and automatic hippocampus segmentation in *in vivo* MRI are quite challenging problems in themselves, and whatever subfield alignment errors we report in this paper would be exacerbated by errors in the segmentation of the overall hippocampus shape. Nevertheless, given the recent interest in subfield-level inference in *in vivo* MRI, we believe that the results reported in the postmortem dataset will be valuable to the field.

The evaluation experiment compares how well shape-based normalization, which does not use intensity cues, performs vis-à-vis diffeomorphic image registration driven by intensity. The latter is treated as a “gold standard”, since it is using all the cues that are available in the *postmortem* dataset, and which would not be available in typical *in vivo* data.

2 Materials and Methods

2.1 Specimens and Imaging

Formalin-fixed brain specimens (≥ 21 days) from three autopsy cases with no abnormal neuropathological findings were studied. Hemispheres were separated from the cerebellum and brain stem, and samples containing the intact hippocampus and not larger than 70mm in diameter were extracted from each hemisphere by making two incisions: the first, orthogonal to the midsagittal plane and parallel to the main axis of the hippocampus, passing through the

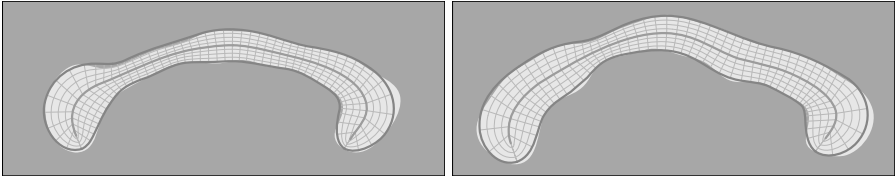

Fig. 2. A conceptual 2D illustration of shape-based normalization via the cm-rep coordinate system. The central curve is the skeleton \mathbf{m} ; the radial lines from the skeleton to the boundary are the spokes; the shape-based mapping between the two models is given by the locations of corresponding grid vertices.

corpus callosum; the second, parallel to the midsagittal plane, removing the lateral-most third of the sample. In our observation, the deformation caused to the hippocampus while cutting the brain was minimal, as the cuts were made a good distance away from the hippocampus.

Images of five hippocampus samples (3 right, 2 left) were acquired on a 9.4 Tesla Varian 31cm horizontal bore scanner (Varian Inc, Palo Alto, CA) using a 70mm ID TEM transmit/receive volume coil (Insight Neuroimaging Systems, Worcester, MA) and a stock multi-slice spin echo sequence. MRI parameters varied slightly across the samples; typical values are $TR/TE=5000/26\text{ms}$; voxel size: $0.2\text{mm} \times 0.3\text{mm} \times 0.2\text{mm}$; matrix: 300×280 ; 130 slices; 45 averages; acquisition time around 15 hours.

2.2 Manual Segmentation

The layered structure of the hippocampus is clearly visible in our images (Fig. 1). One of the authors ([omitted for blind review]) performed the segmentation manually in ITK-SNAP (itksnap.org), using the Duvernoy atlas [7] as the main reference, and taking as much as 80 hours to label each hippocampus. The segmentation included the following labels: CA1, CA2+CA3, DG and VHS+SR. The CA4 subfield was also segmented but, following [1], we treat it as a component of the DG.

2.3 Shape-Based Normalization

Shape-based normalization uses the continuous medial representation (cm-rep) method [20, 21]. A deformable cm-rep model is fitted to each binary segmentation of the hippocampus, so as to maximize the overlap between the model and the binary image, while minimizing distortion across models. As the cm-rep model deforms, the method preserves the branching topology of its skeleton, making it possible to leverage medial geometry for normalization and shape analysis.

A cm-rep model is defined as follows. A triangle mesh is used to represent the skeleton of the model. Each mesh node consists of a point $\mathbf{m} \in \mathbb{R}^3$ and a positive *radius* value R . The mesh is constructed by recursive subdivision of a coarse mesh using Loop subdivision rules [11]. The boundary of the model consists of two

surface patches \mathbf{b}^+ and \mathbf{b}^- , one on each side of the skeleton. These boundary patches are derived from the skeleton mesh using the *inverse skeletonization* formula:

$$\mathbf{b}^\pm = \mathbf{m} + R \left(-\nabla_{\mathbf{m}}R \pm \sqrt{1 - \|\nabla_{\mathbf{m}}R\|^2} \mathcal{N}_{\mathbf{m}} \right), \tag{1}$$

where $\nabla_{\mathbf{m}}R$ denotes the Riemannian (surface) gradient of R on \mathbf{m} and $\mathcal{N}_{\mathbf{m}}$ denotes the unit normal to \mathbf{m} . These first-order properties are computed using finite difference approximations. Constraints are in place to ensure that the two boundary patches share a common edge and do not self-intersect, thus forming a boundary of a simple region in \mathbb{R}^3 [21].

The interior of the cm-rep model is spanned by line segments, called *spokes*, which extend from points \mathbf{m}_i on the skeleton to the corresponding points \mathbf{b}_i^+ and \mathbf{b}_i^- on the model’s boundary and which are orthogonal to the boundary. As argued in [20] and illustrated in Fig. 2, the spokes form a shape-based coordinate system on the interior of the cm-rep model.

In order to establish correspondences between cm-rep models fitted to different hippocampi, we minimize the variance in Euclidean distance between corresponding pairs of points in the shape-based coordinate system. This is done in an iterative process, to allow each model to be fitted in parallel. The correspondence energy function for model s at iteration t has the form

$$E_{\text{corr}}^{s,t} = \sum_i \sum_{j \in N(i)} (d_{ij}^{s,t} - \bar{d}_{ij}^{t-1})^2, \tag{2}$$

where $N(i)$ denotes the grid points adjacent to grid point i , $d_{ij}^{s,t}$ is the Euclidean distance between grid points i and j in model s at iteration t , and \bar{d}_{ij}^{t-1} is the average of this distance across all models at the previous iteration.

2.4 Deformable Registration

We use a diffeomorphic fluid warping method known as *Symmetric Normalization (SyN)* [2] to perform pairwise registration between hippocampus images. Given an image match metric Π (in our case, normalized cross-correlation), registration of images I and J seeks a pair of diffeomorphic maps ϕ_1, ϕ_2 that minimize

$$\begin{aligned} E(I, J, \phi_1, \phi_2) = & \Pi[I(\phi_1(\mathbf{x}, \frac{1}{2})), J(\phi_2(\mathbf{x}, \frac{1}{2}))] + \\ & + \int_0^{\frac{1}{2}} \|\mathbf{v}_1(\mathbf{x}, t)\|_L dt + \int_0^{\frac{1}{2}} \|\mathbf{v}_2(\mathbf{x}, t)\|_L dt, \\ & \text{subj. to } \frac{\partial \phi_i(\mathbf{x}, t)}{\partial t} = \mathbf{v}_i(\phi_i(\mathbf{x}, t), t), \quad i = 1, 2. \end{aligned} \tag{3}$$

Symmetric diffeomorphic maps from I to J and from J to I are given, respectively, by $\phi_2^{-1} \circ \phi_1$ and $\phi_1^{-1} \circ \phi_2$. Binary masks of the hippocampus are incorporated into the registration because the goal of registration in this experiment is to establish an upper bound on the performance of shape-based normalization.

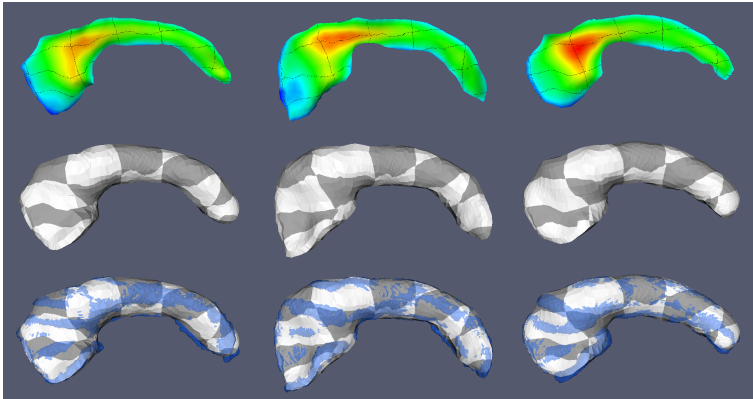

Fig. 3. Examples of cm-rep model fitting. The models’ skeletons are shown in the top row, with color representing the radius field R (red: thicker, blue: thinner). The boundary is plotted in the middle row, with the checkerboard pattern showing the correspondence between models. The last row superimposes in semi-transparent blue the boundaries binary segmentations to which these models were fitted.

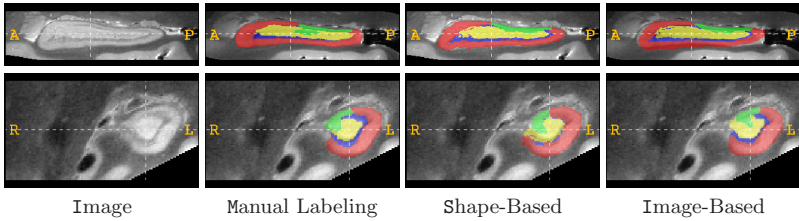

Fig. 4. Comparison of subfield labeling in two leave-one-out experiments (top row shows sample 3L in sagittal plane; second row shows sample 2R in coronal plane). Shown are the manual segmentation of the subfields, the labeling using shape-based normalization (via cm-reps) and the labeling using image registration.

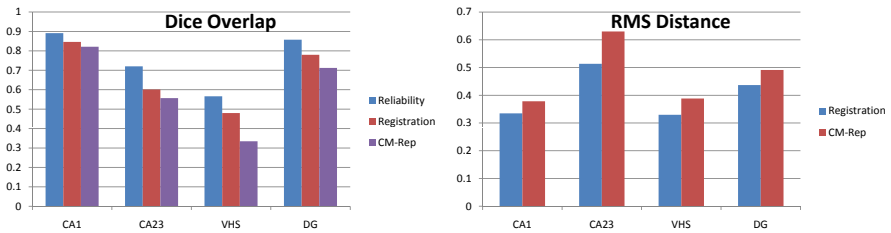

Fig. 5. Average Dice overlap (left) and average root mean square boundary distance (right) between cm-rep based subfield labeling and the manual segmentation, compared to registration-based labeling. The overlap plot also includes overlap between repeated manual segmentations by the same rater as a reference.

2.5 Evaluation of Subfield Alignment

Quantitative evaluation of the alignment of hippocampal subfields via shape-based and image-based normalization is performed in the leave-one-out framework. For a given hippocampus image I_s , a deformation field from each other hippocampus image to I_s is constructed. In the case of image registration, this field is produced by the registration algorithm; in the case of cm-rep normalization, the field is interpolated from the correspondences assigned by the coordinate system. The manually generated subfields labels for every image except I_s are deformed into the space of I_s using these warp fields, and a consensus labeling of I_s is produced by applying the STAPLE algorithm [17] to the warped labels. This consensus segmentation of I_s is compared to the manual segmentation of I_s in terms of Dice overlap and root mean square boundary distance.

3 Results

Fig. 3 illustrates cm-rep models fitted to binary hippocampus segmentations. A checkerboard map is used to illustrate the correspondence between different models. The cm-rep models do not fit the binary segmentations with complete accuracy. This is caused by the fact that the cm-rep model is constrained to have a skeleton of predefined branching topology, as well as by the contribution of the correspondence term. The average Dice overlap between the fitted models and the segmentations is 0.93. The greatest mismatch occurs in the head of the hippocampus, which has complex folding features. These features are not typically seen in hippocampus segmentations in *in vivo* data, for which the accuracy of cm-rep fitting is somewhat higher (0.95) [20].

Fig. 4 compares the labeling of hippocampal subfields in some of the cross-validation experiments. For each experiment, the labeling achieved by image-based registration, cm-rep normalization and the target manual segmentation are shown. The average over all five samples of the overlap between the manual segmentation of the subfields in each hippocampus and the segmentation generated by cm-rep normalization is plotted in Fig. 5 for each subfield, compared to the same overlap computed for image-based normalization. These overlaps are also compared to the average overlap between repeated manual segmentations by the same rater (these reliability measurements were computed only on a subset of slices). A similar comparison of root mean square distance is also shown in Fig. 5.

4 Discussion and Conclusions

The results of our evaluation experiment are encouraging but also open to interpretation. The fact that shape-based normalization, which does not use any intensity information, performs only slightly worse than image registration for subfield labeling is significant. It suggests that it may be possible to use subfield

maps in the analysis of low resolution *in vivo* datasets where intensity information inside of the hippocampus is not informative for subfield differentiation. On the other hand, it has to be recognized that the overall error associated with subfield labeling, whether manual, image-based or shape-based, is substantial, even in this high-resolution postmortem dataset. It is likely that additional improvements to the segmentation protocol and the computational techniques used in this paper would result in greater consistency. Nevertheless, subfield mapping in *in vivo* datasets, which is exacerbated by the difficulty of segmenting the hippocampus itself, will likely be of limited accuracy for years to come.

Limitations of this paper include the fact that evaluation was performed on postmortem data, thus the results we report may not be representative of performance in *in vivo* datasets. There may be nonuniform shape changes introduced across the hippocampus by the preparation of brain samples after autopsy. Also, the current postmortem dataset is small and does not include pathology. We are working to address these limitations, by acquiring additional data, as well as by incorporating more advanced hippocampus-specific *in vivo* imaging techniques (e.g. [22]) into our analysis. Despite the limitations, we believe that the proposed technique, as well as the postmortem hippocampus atlas on which is based, will be of value to morphometric studies of aging and dementia. Perhaps the ‘safest’ way to apply the technique is in a longitudinal study, where fluid registration can be used to derive a subject-specific atlas image, and shape-based subfield labeling would be applied to the atlas.

Acknowledgement

This project is supported by NIH grants AG027785, NS061111, MH068066 and NS045839, and the Pilot Project Award from the Penn Comprehensive Neuroscience Center.

References

1. Amaral, D.G., Scharfman, H.E., Lavenex, P.: The dentate gyrus: fundamental neuroanatomical organization (dentate gyrus for dummies). *Prog. Brain. Res.* 163, 3–22 (2007)
2. Avants, B.B., Epstein, C.L., Grossman, M., Gee, J.C.: Symmetric diffeomorphic image registration with cross-correlation: Evaluating automated labeling of elderly and neurodegenerative brain. *Med. Image Anal.* (June 2007) (in press)
3. Bobinski, M., Wegiel, J., Tarnawski, M., Bobinski, M., Reisberg, B., de Leon, M.J., Miller, D.C., Wisniewski, H.M.: Relationships between regional neuronal loss and neurofibrillary changes in the hippocampal formation and duration and severity of alzheimer disease. *J. Neuropathol. Exp. Neurol.* 56(4), 414–420 (1997)
4. Braak, H., Braak, E.: Neuropathological staging of alzheimer-related changes. *Acta Neuropathol.* 82(4), 239–259 (1991)
5. Braak, H., Braak, E.: Staging of alzheimer’s disease-related neurofibrillary changes. *Neurobiol Aging* 16(3), 271–278 (1995) (discussion 278–284)

6. Csernansky, J.G., Wang, L., Swank, J., Miller, J.P., Gado, M., McKeel, D., Miller, M.I., Morris, J.C.: Preclinical detection of alzheimer's disease: hippocampal shape and volume predict dementia onset in the elderly. *Neuroimage* 25(3), 783–792 (2005)
7. Duvernoy, H.M.: *The human hippocampus, functional anatomy, vascularization and serial sections with MRI*, 3rd edn. Springer, Heidelberg (2005)
8. Eriksson, P.S., Perfilieva, E., Björk-Eriksson, T., Alborn, A.M., Nordborg, C., Petersen, D.A., Gage, F.H.: Neurogenesis in the adult human hippocampus. *Nat. Med.* 4(11), 1313–1317 (1998)
9. Jack, C.R., Petersen, R.C., Xu, Y., O'Brien, P.C., Smith, G.E., Ivnik, R.J., Tangalos, E.G., Kokmen, E.: Rate of medial temporal lobe atrophy in typical aging and Alzheimer's disease. *Neurology* 51(4), 993–999 (1998)
10. Kuhn, H.G., Dickinson-Anson, H., Gage, F.H.: Neurogenesis in the dentate gyrus of the adult rat: age-related decrease of neuronal progenitor proliferation. *J. Neurosci.* 16(6), 2027–2033 (1996)
11. Loop, C., DeRose, T.: Generalized b-spline surfaces of arbitrary topology. In: *Computer Graphics (ACM SIGGRAPH Proceedings)*, pp. 347–356 (1990)
12. Miller, M.I., Trounevé, A., Younes, L.: Geodesic shooting for computational anatomy. *J. Math. Imaging Vis.* 24(2), 209–228 (2006)
13. Squire, L.R., Stark, C.L., Clark, R.E.: The medial temporal lobe. *Annu. Rev. Neurosci.* 27, 279–306 (2004)
14. van Praag, H., Schinder, A.F., Christie, B.R., Toni, N., Palmer, T.D., Gage, F.H.: Functional neurogenesis in the adult hippocampus. *Nature* 415(6875), 1030–1034 (2002)
15. Visser, P.J., Verhey, F.R.J., Hofman, P.A.M., Scheltens, P., Jolles, J.: Medial temporal lobe atrophy predicts Alzheimer's disease in patients with minor cognitive impairment. *J. Neurol Neurosurg Psychiatry* 72(4), 491–497 (2002)
16. Wang, L., Miller, J.P., Gado, M.H., McKeel, D.W., Rothermich, M., Miller, M.I., Morris, J.C., Csernansky, J.G.: Abnormalities of hippocampal surface structure in very mild dementia of the Alzheimer type. *Neuroimage* 30(1), 52–60 (2006)
17. Warfield, S.K., Zou, K.H., Wells, W.M.: Simultaneous truth and performance level estimation (STAPLE): an algorithm for the validation of image segmentation. *IEEE Trans. Med. Imaging* 23(7), 903–921 (2004)
18. West, M.J., Kawas, C.H., Stewart, W.F., Rudow, G.L., Troncoso, J.C.: Hippocampal neurons in pre-clinical alzheimer's disease. *Neurobiol. Aging* 25(9), 1205–1212 (2004)
19. Yushkevich, P., Avants, B., Pluta, J., Minkoff, D., Pickup, S., Liu, W., Detre, J., Grossman, M., Gee, J.: Building an atlas of hippocampal subfields using post-mortem MRI. In: *IEEE International Symposium on Biomedical Imaging: Macro to Nano (to appear, 2008)*
20. Yushkevich, P.A., Zhang, H., Gee, J.: Continuous medial representation for anatomical structures. *IEEE Trans. Med. Imaging* 25(2), 1547–1564 (2006)
21. Yushkevich, P.A., Zhang, H., Simon, T.J., Gee, J.C.: Structure-specific statistical mapping of white matter tracts. *Neuroimage* 41(2), 448–461 (2008)
22. Zeineh, M.M., Engel, S.A., Thompson, P.M., Bookheimer, S.Y.: Dynamics of the hippocampus during encoding and retrieval of face-name pairs. *Science* 299(5606), 577–580 (2003)